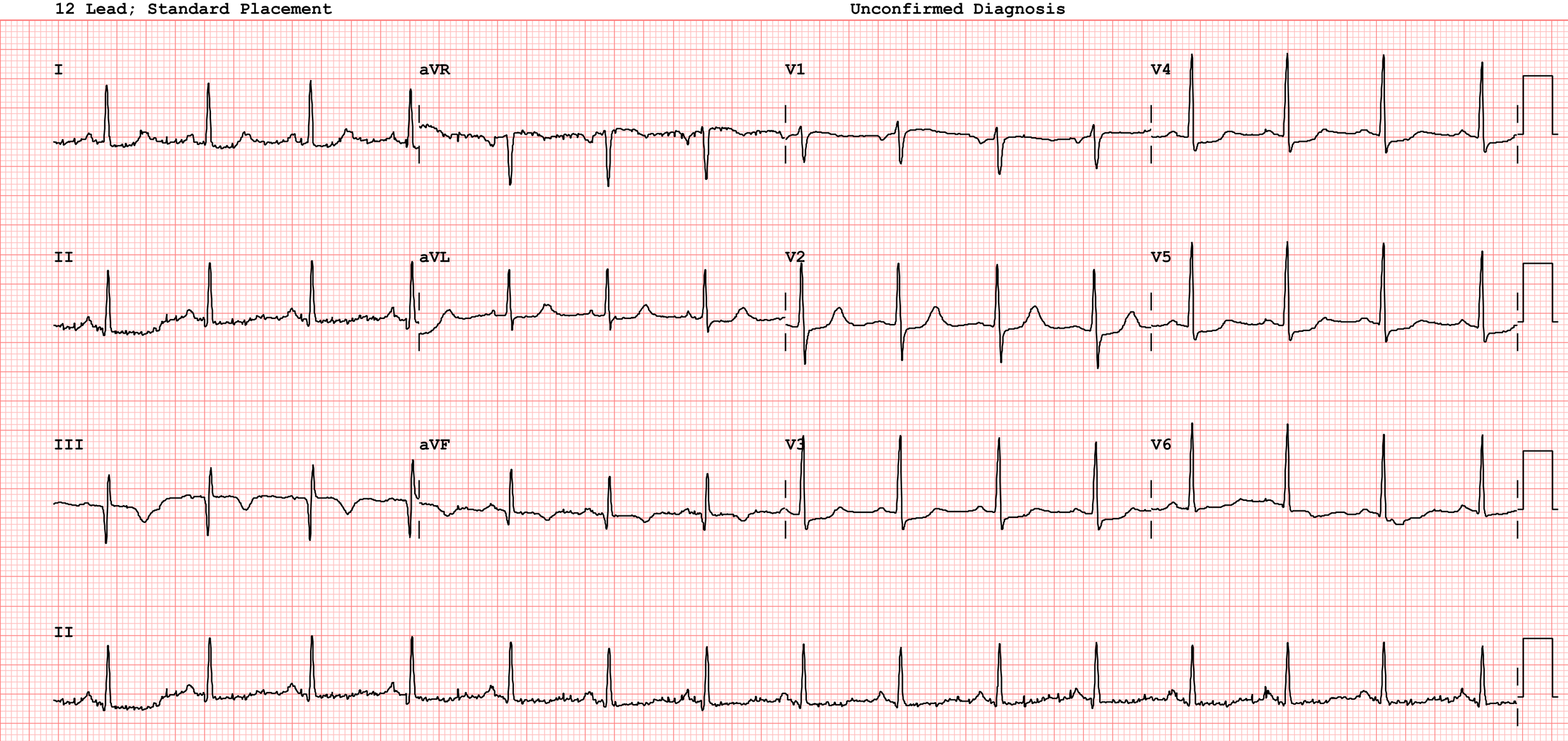
CHANDAVATHU KOUSALYA 22/08/2022 10:33:08

60 Years Female SRINIVASA HEART CENTRE,HNK,WGL.

Rate	89	. SINUS RHYTHM	normal P axis, V-rate 50- 99
RR	674	. INFEROPOSTERIOR INFARCT, RECENT	prom R & STd V1-3 or Q & STe V7-9
PR	158		
QRSD	91		
QT	389		
QTcB	474		
QTcF	444		
--AXIS--			
P	39		
QRS	23		
T	-46		

- ABNORMAL ECG -

12 Lead; Standard Placement Unconfirmed Diagnosis



Device: Speed: 25 mm/sec Limb: 10 mm/mV Chest: 10.0 mm/mV F 60~ 0.15-150 Hz 100B CL P?